



LIFE CARE REGENERATION ASSOCIATION

Registered Under Societies Registration Act, XXI of 1860 Regn. No. S-57088
An Institution & Rehabilitation Center for Child Development

Sponsorship form for financial Assistance for Heart Surgery & Treatment

Patient's Details

Patient Name: Mst. MOHIT **UHID: 100289497**

Concern Doctor: Dr. RAJESH SHARMA (Marengo Asia Hospital)

Disease: S/P BDG (Bidirectional Glenn)

Treatment Advised: RASTELLI Procedure (Open heart surgery)

DOB: 25-01-2010 / Age: 14.7 Years / Studying: Class 9th / Height: 130cm / Weight: 30 Kgm / Sex: Male

Mohit is 14.7 years old heart patient. He has got a heart disease CHD by birth and he undergone for his 1st surgery in 2015, when he was 5 yrs old.

Now he has been evaluated by Dr RAJESH SHARMA and found to have case of S/P BDG heart disease. He advised him for Rastelli procedure (open heart surgery). He needs this surgery as soon as possible to protect his heart from ongoing damage. His surgery will take place at MARENGO ASIA HOSPITAL, Faridabad.

But surgery and treatment is expensive. He belongs to a poor family. His father works as a Painter (Whitewash). Due to very poor condition of family. They are unable to afford the expenses (Rs. 500,000/-) of the surgery & treatment.

So their request to 'LCRA' to sponsor the surgery and treatment expenses of the child.



Mst. MOHIT

Dr. Rajesh Sharma
Clinical Director
Paediatrics CTVS
Reg. No. DMC 65298
QRG Medicare Limited
Sec-16, Faridabad

Family Details

Father Name:	Sh. PRABHU DAYAL	Age: 51 Yrs	Education: 5 th Passed	Occupation: Painter (Whitewash)
Mother Name:	Smt. KAMLESH	Age: 48 Yrs	Education: NIL	Occupation: Housewife
Family members:	4 (Four)	No. of Children:-	2 (Boys)	
Number of Earning Person:	1 (One)	Annual Income Approx:	Rs. 110,000/- (One lakh ten thousand only)	
Permanente Address:	B-461, Hari Enclave Part-2, Kjrari Suleman Nagar, Delhi-110086.			

Medical Treatment Details

UHID No:	100289497	Date of Admission/Surgery:-	_____
Diagnosis Disease:	S/P BDG (Bidirectional Glenn)		
Treatment Prescribed:	RASTELLI Procedure (Open heart surgery)		
Concerned Doctor and Surgeon Name:	Dr. RAJESH SHARMA		

Expenditure for which financial assistance required:-

Total Cost of Surgery:	Rs. 600,000/-
Other discount from hospital:	Treatment under poor patient category
Total Cost of Surgery after Discount:	Rs. 500,000/-
Funds arranged from other sources:	Rs. 250,000/-
Now total funds required for surgery:	Rs. 250,000/- (Two Lakh fifty thousand only)

Hospital Name & Address
Marengo Asia Hospital
1, Sec-16 Faridabad-121002



Life Care Regeneration Association®
Head Office:- A-223, LGF, Shivalik,
Malviya Nagar, New Delhi-110017
for LCRA seal

Authorised Signatory

Doctor's Name with Dept. & Seal
Dr. RAJESH SHARMA (Director)

(Dept of Peds. CVTS, Marengo Asia Hospital)

Dr. Rajesh Sharma
Clinical Director
Paediatrics CTVS
Reg. No. DMC 65298
QRG Medicare Limited
Sec -16, Faridabad

Declaration:-

I declare that the information given above is true and I am not able and not in position to afford the treatment expenses of the child.

Signature of the Parents/Guardian

Date: 19-09-2024

Place: New Delhi

All Contribution to 'LCRA' are exempted from Income Tax Under Section 80G of I.T.Act,1961 DIT(E)2008-09/L-669/1186

-: Your Support Can Be Save Someone Life :-

Head Office: - A-223 LGF, Shivalik, Malviya Nagar, New Delhi-110017
Branch Office: - B-304 LGF, Chattarpur Extn., Behind Nanda Hospital, New Delhi-110074
Rehabilitation Center: - B-97/2, Chattarpur Extn. Nr. Nanda Hospital New Delhi-110074
Website : www.lcraindia.org, E-mail : info@lcraindia.org
Phone : 011-46051431, 46016644, 9910061644

17/9/2024

Mohit

14yr/M.

UHID: 100289497

TGA VSD PS

Pulm valve thin - Mainly subvalva LVOTO.
Good both ventricles. LV route to Ao.
slp Bidirectional flow at AHMS - 2015.

Cyanosis ++

Suitable for Rastelli / Root transfer / AAO +
VSD cl + LVOT resection.

Adv Early corrective surgery.

Dr. Rajesh Sharma
Clinical Director
Paediatrics CTVS
Reg. No. DMC 65298
QRG Medicare Limited
Sec -16, Faridabad



QRG Medicare Limited

Registered Address: Plot No 67/1, Off Science City Road, Sola, Ahmedabad, Gujarat 380060

Correspondence Address: Marengo Asia Hospitals, Plot No. 1, HUDA Staff Colony, Sector 16, Faridabad, Haryana 121002

©1800 309 9999 helpdesk@marengoasia.com CIN No. U74999GJ2010PLC133972

September 17, 2024

TO WHOM IT MAY CONCERN

Mr. Mohit, 14 Years 7 months old male, UHID # 100289497; is a known case of S/P BDG). He needs to undergo open heart surgery (Rastelli) at the earliest to protect his heart from ongoing damage.

Cost of surgery (approximately) would come to (in INR/for 10 days stay) Marengo Asia Hospital, Faridabad, India is Rs, 5,00,000/-.

The family is financially challenged and in need for help for the same.

Regards,



Dr. Rajesh Sharma

Dr. Rajesh Sharma
Clinical Director
Paediatrics CTVS
Reg. No. DMC 65298
QRG Medicare Limited
Sec -16, Faridabad

QRG Medicare Limited

Registered Address: Plot No 67/1, Off Science City Road, Sola, Ahmedabad, Gujarat 380060

Correspondence Address: Marengo Asia Hospitals, Plot No. 1, HUDA Staff Colony, Sector 16, Faridabad, Haryana 121002

©1800 309 9999 ✉ helpdesk@marengoasia.com CIN No. U74999GJ2010PLC133972



NAME:	MOHIT	OPD:
AGE/SEX :	14 Yrs/M	UHID: 100273922
REFERRING DR.	RAJESH SHARMA	
INDICATION:	CHD	DATE: 17.09.2024

Transthoracic Echo-Doppler Report

Cardiac Position:

Abdominal Situs Solitus
Levocardia

Cardiac Segments:

Atrial Situs Solitus
D-Loop Ventricle
D malposed great vessels
AV concordance
DORV

Two Patent AV Valve

Vcins & Atria:

Intact inter atrial septum
Normal RA size
Normal LA size
S/P Right BD Glenn shunt, Patent BD Glenn with flow reversal seen (due to antegrade flow)
Normal Pulmonary Venous Drainage

Atrioventricular Canal:

Normal Mitral Valve
Normal Tricuspid Valve

Conotruncus:

Pulmonary Stenosis
Normal Aortic Valve

Ventricles:

Normal Left Ventricle size
Normal Right Ventricle
Large infundibular VSD with sub pulmonic extension (VSD routable),
Posterior deviation of conal septum causing sub valvar PS, PS peak PG 50mmHg.

Great Arteries:

No evidence of coarctation of aorta
No evidence of valvar aortic stenosis / Supravalvar aortic stenosis
Left aortic arch

Function:

Normal LV Function
Normal RV Function

Pericardium:

Normal
No pericardial effusion



QRG Medicare Limited

Registered Address: Plot No 67/1, Off Science City Road, Sola, Ahmedabad, Gujarat 380060
Correspondence Address: Marengo Asia Hospitals, Plot No. 1, HUDA Staff Colony, Sector 16, Faridabad, Haryana 121002
☎1800 309 9999 ■ helpdesk@marengoasia.com CIN No. U74999GJ2010PLC133972

Shunts:

No Atrial shunt
Ventricular shunt, L-R shunt
No Ductal shunt

Hemodynamics:

Normal TV velocity
Normal MV velocity
Increased PV velocity
Normal AV velocity
No mitral regurgitation
No tricuspid regurgitation
No aortic regurgitation
No pulmonary regurgitation

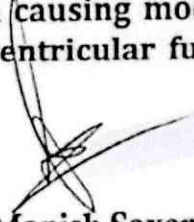
Intervention:

S/P right BD Glenn shunt.

Final Interpretation

S/P Right BD Glenn shunt, Patent BD Glenn with flow reversal seen (due to antegrade flow). DORV. D malposed great vessels. Large infundibular VSD with sub pulmonic extension (VSD routable), L-R shunt. Posterior deviation of conal septum causing moderate sub valvar PS. PS peak PG 50mmHg. Normal ventricular function. No pericardial/ pleural effusion.

Dr. Manisha Chakrabarti
Senior Consultant
Dept. Of Pediatric Cardiology


Dr. Manish Saxena
Senior consultant
Dept. Of Pediatric Cardiology



QRG Medicare Limited

Registered Address: Plot No 67/1, Off Science City Road, Sola, Ahmedabad. Gujarat 380060
Correspondence Address: Marengo Asia Hospitals, Plot No. 1, HUDA Staff Colony, Sector 16, Faridabad, Haryana 121002
☎ 1800 309 9999 ✉ helpdesk@marengoasia.com CIN No. U74999GJ2010PLC133972

भारत सरकार
Government of India

आधार नं. Issued: 01/06/2013



प्रभु दयाल
Prabhu Dayal
जन्म तिथि/DOB: 01/01/1973
पुरुष/ MALE

XXXX XXXX 5975
VID : 9104 5604 2146 2032

मेरा आधार, मेरी पहचान

भारत सरकार
Government of India

Issue Date: 16/11/2014



मोहित
Mohit
जन्म तिथि/DOB: 25/01/2010
पुरुष/ MALE


XXXX XXXX 5371
VID : 9179 4918 1147 9017

मेरा आधार, मेरी पहचान

भारतीय विशिष्ट पहचान प्राधिकरण
Unique Identification Authority of India

पता:
S/O महादेव प्रसाद, बी-461, ब्लॉक-बी, हरी एन्क्लेव, पार्ट-2, किरारी सुलेमान नगर, सुल्तानपुरी सी ब्लॉक, उत्तर पश्चिमी, दिल्ली - 110086

Address:
S/O Mahadev Prasad, B-461, Block-B, Hari Enclave, Part-2, Kirari Suleman Nagar, PO: Sultanpur C Block, DIST: North West Delhi, Delhi - 110086



XXXX XXXX 5975
VID : 9104 5604 2146 2032

1947 | help@uidai.gov.in | www.uidai.gov.in

भारतीय विशिष्ट पहचान प्राधिकरण
Unique Identification Authority of India

पता:
S/O प्रभु दयाल, बी-461, ब्लॉक-बी, हरी एन्क्लेव, पार्ट-2, किरारी सुलेमान नगर, उत्तर पश्चिमी, दिल्ली - 110086

Address:
S/O Prabhu Dayal, B-461, Block-B, Hari Enclave, Part-2, Kirari Suleman Nagar, North West Delhi, Delhi - 110086



XXXX XXXX 5371
VID : 9179 4918 1147 9017

1947 | help@uidai.gov.in | www.uidai.gov.in