

# LIFE CARE REGENERATION ASSOCIATION

Registered Under Societies Registration Act. XXI of 1860 Regn. No. S-57088  
An Institution & Rehabilitation Center for Child Development

## Financial Assistance for Heart Surgery & Treatment

### Patient's Details



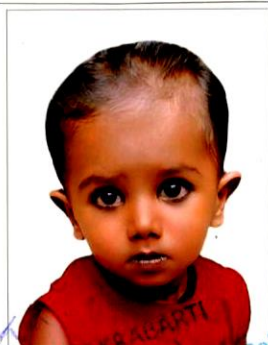

**Patient Name:** Master SOM KUMAR

**UHID:** 100310047

**Concern Doctor:** Dr. MANISHA CHAKRABARTI (Marengo Asia Hospitals)

**Patient Disease:** CHD (Congenital heart disease)

**Treat. Advised:** TOF procedure (Open heart surgery)

**DOB:** 29-01-2024 / **Age:** 1.3 Yr. / **Height:** 85cm / **Weight:** 8 Kgm / **Sex:** Male

Som Kumar is 1.3 yr old heart patient. He has got a heart disease CHD by birth and he has been evaluated by Dr. Manisha Chakrabarti and found to have CHD heart disease.

Dr. Manisha advised him for TOF procedure (open heart surgery). He needs this procedure as soon as possible to protect his heart from ongoing damage. His surgery will take place at MARENGO ASIA HOSPITALS, FBD.

But surgery and treatment are expensive. He belongs to a poor family. His father work as a Data Entry operator in Patana, Bihar. Due to very poor condition of family. They are unable to afford the expenses approx. Rs. 400,000/- (four lakhs only) of the surgery and treatment.

So, their request to 'LCRA' to sponsor the surgery and treatment expenses of the child/patient.

### Family Details

**Father Name:** Sh. MUKESH KUMAR **Age:** 34 Yrs **Education:** 12<sup>th</sup> Passed **Occupation:** Data Entry Operator  
**Mother Name:** Smt. GUNJAN KUMARI **Age:** 25 Yrs **Education:** 10<sup>th</sup> Passed **Occupation:** Housewife  
**Family members:** 3 (Three) **No. of Children:-** 1 Boy  
**Number of Earning Person:** 1 (One) **Annual Income Approx:** Rs. 120,000/- (One lakh twenty thousand only)  
**Permanente Address:** Sulemanpur, Golakpur, Jehanabad, Bihar - 804420.

### Medical Treatment Details

**UHID No:** 100310047 **Date of Admission/Surgery:-** \_\_\_\_\_  
**Diagnosis Disease:** CHD (Congenital heart disease)  
**Treatment Prescribed:** TOF Procedure (Open heart surgery)  
**Concerned Doctor and Surgeon Name:** Dr. MANISHA CHAKRABARTI

#### Financial assistance required:-

**Total Cost of Surgery:** Rs. 500,000/- approx.  
**Other discount from hospital:** Treatment under poor patient category  
**Total Cost of Surgery after Discount:** Rs. 400,000/- approx.  
**Family contribution:** Rs. 50,000/-  
**Hospital arranged funds from other sources:** Rs. 150,000/- approx.  
**Now total funds required for surgery:** Rs. 200,000/-  
(Two Lakhs only)

**Hospital Name & Address**  
Marengo Asia Hospital  
1, Sec-16 Faridabad-121002

**Doctor's Name with Dept./Seal**  
Dr. MANISHA CHAKRABARTI  
(Sr. Consultant, Ped. Cardiology)



Life Care Regeneration Association®  
Head Office:- A-223, LGF, Shivalik,  
Malviya Nagar, New Delhi-110017  
for LCRA seal

**Dr. MANISHA CHAKRABARTI**  
M.B.B.S., M.D. (Paediatrics)  
F.N.B. (Ped. Cardiology), N.B.S. (Ped. Cardiology)  
Visiting Fellow, Sick Kids, Toronto, Canada  
Sr. Consultant Deptt. of Pediatric Cardiology  
Reg. No. HN 10944  
QRG Medicare Pvt. Ltd.  
Sector-16, Faridabad  
Date: 02 - 05- 2025  
Place: New Delhi

#### Declaration:-

I declare that the information given above is true and I am not able and not in position to afford the treatment expenses of the child.

*Mukesh Kumar*

Signature of the Parents/Guardian

Authorised Signatory

All Contribution to 'LCRA' are exempted from Income Tax Under Section 80G of I.T.Act,1961 DIT(E)2008-09/L-669/1186

-: Your Support Can Be Save Someone Life :-

Date: 23.04.2025

**TO WHOM IT MAY CONCERN**

This is to certify that Master SOM Kumar, aged 01 Yrs/2 months/ 25 days /Male UHID no. 100310047, S/O Mukesh Kumar, R/O Sulempur, Golakpur, Jehanabad, Bihar 804420 is suffering from congenital heart disease (Tetralogy of Fallot). He needs open heart surgery (TOF total correction as soon as possible).

The approximate cost of procedure in Marengo Asia hospital is Rs. 401000/-. He belongs to poor family and needs financial assistance.

If any query, please feel free to contact me.

With regards,



**Dr. Manisha Chakrabarti,**  
**Senior Consultant,**  
**Dept. Of Paediatric Cardiology,**  
**Marengo Asia Hospital**

This letter is issued to help for financial assistance for surgery.

**Dr. MANISHA CHAKRABARTI**  
**M.B.B.S., M.D. (Paediatrics)**  
**F.N.B. (Ped. Cardiology) , N.B.E. (Delhi)**  
**Visiting Fellow, Sick Kids, Toronto, Canada**  
**Sr. Consultant Deptt. of Pediatric Cardiology**  
**Reg. No. HN 10944**  
**QRG Medicare Pvt. Ltd.**  
**Sector-16, Faridabad**

**QRG Medicare Limited**

**Registered Address:** Plot No 67/1, Off Science City Road, Sola, Ahmedabad, Gujarat 380060

**Correspondence Address:** Marengo Asia Hospitals, Plot No. 1, HUDA Staff Colony, Sector 16, Faridabad, Haryana 121002

©1800 309 9999 ■ helpdesk@marengoasia.com CIN No. U74999GJ2010PLC133972





**DR. MANISHA CHAKRABARTI**  
MBBS, M.D. (PEDIATRICS),  
FNB. (PEDIATRIC CARDIOLOGY, NBE)  
VISITING FELLOW, SICK KIDS HOSPITAL, TORONTO, CANADA  
SR. CONSULTANT, DEPT OF PAEDIATRIC CARDIOLOGY AND FETAL CARDIOLOGY  
REGN- 51623  
PH- 09818982826  
EMAIL- [MANISHAMUKH@HOTMAIL.COM](mailto:MANISHAMUKH@HOTMAIL.COM)

25/3/2025

ID-No. - 100310047

Som Kumar

Age - 1 yr / M.

cfb Bleemess f body & lips  
While crying increased  
Ddag at 2-5 months ↑  
age as TOF.

SLR HR-120/min.  
PR-30/min cy+.  
ENS-S.N. cl+.  
2 single  
ESM WSB.  
Sats-75%.

Echo.

Tetralogy of Fallot.  
Narrowed Perimembranous aortic override  
R-L shunt.  
Severe valvular + subpulmonary PS.  
Concomitant aortic branch PAs.  
Dilated RV  
Normal ventr syst function

Plan.

- ① Needs open heart  
Surgery for TOF total  
connection - early.
- ② Tab Cipran 10 mg.  
1 tab twice  
daily.
- ③ Spz vitafol - 4ml  
once daily.
- ④ VitD<sub>3</sub> - 4000 IU  
daily.





**QRG Medicare Limited**

Registered Address: Plot No 67/1, Off Science City Road, Sola, Ahmedabad, Gujarat 380060

Correspondence Address: Marengo Asia Hospitals, Plot No. 1, HUDA Staff Colony, Sector 16, Faridabad, Haryana 121002

©1800 309 9999 ■ helpdesk@marengoasia.com CIN No. U74999GJ2010PLC133972



# MAHAVIR HEART HOSPITAL

6th Floor, Mahavir Vatsalya Aspatal, LCT Ghat, Mainpura, Patna  
E-mail : mahavirhearthospital@gmail.com

Ref No. ....

Date:- .....

Patient's Name: MR. SOM KUMAR	Date: 26.04.2024
MRN: MVA 2425/4426	Age/Sex: 2 ½ MONTHS/M
Ref. by Dr.: VIVEK NANDAN, DCH, DNB	OPD

## ECHOCARDIOGRAPHY REPORT

1. Situs solitus, Levocardia
2. AV-VA Concordant
3. SVC & IVC to dilated RA; All pulmonary veins to LA
4. Interatrial septum: PFO, BD flow
5. Interventricular septum: Large sized, malaligned perimembranous (PM) VSD with outlet extension, BD flow; <50% aortic override; Additional 2 small apical VSD present
6. A-V Junction: Normal valves; Mild TR, No MR
7. V-A Connection: Aorta from LV, PA from RV; No AS/AR  
Severe infundibular & supra-valvar PS, gdt-58 mmHg; MPA-6 mm; Confluent & fair sized branch PAs; RPA-5 mm, LPA-6 mm (McGoon=.1.8)
8. Ventricles: Dilated RV; Normal sized LV; Normal biventricular contractility
9. Aortic arch: Right arch with normal branching pattern; No CoA/PDA
10. Others: Two coronaries (No coronary crossing RVOT); No PE/Vegetation

### **Conclusion: CYANOTIC CHD**

**Tetralogy of Fallot' (TOF)**

**Large sized, malaligned PM VSD**

**Additional 2 small apical VSD present**

**Severe valvar & supra-valvar Pulmonary Stenosis**







**Confluent & fair sized branch PAs**

**Dilated RA & RV**

**No PDA/MAPCA**

  
**Dr (Maj) Prabhat Kumar**  
MD, FNB (Pediatric Cardiology)  
Consultant Pediatric Cardiologist  
MAHAVIR HEART HOSPITAL, PATNA



	<b>भारत सरकार</b> Government of India			<b>भारतीय विशिष्ट पहचान प्राधिकरण</b> Unique Identification Authority of India	
Aadhaar No. Issued: 19/12/2014		मुकेश कुमार Mukesh Kumar जन्म तिथि/DOB: 10/02/1991 पुरुष/ MALE		पता: आत्मज: कमलेश प्रसाद, सुलेमानपुर, गोलाकपुर, कजिसराई, जहानाबाद, बिहार - 804420 Address: S/O: Kamlesh Prasad, sulemanpur, Golakpur, PO: Kazisarai, DIST: Jehanabad, Bihar - 804420	
आधार पहचान का प्रमाण है, नागरिकता या जन्मतिथि का नहीं। इसका उपयोग सत्यापन (ऑनलाइन प्रमाणीकरण, या क्यूआर कोड/ऑफलाइन एक्सएमएल की स्कैनिंग) के साथ किया जाना चाहिए। Aadhaar is proof of identity, not of citizenship or date of birth. It should be used with verification (online authentication, or scanning of QR code / offline XML).			Details as on: 24/04/2025		
*** ** 2844			*** ** 2844 VID : 9148 9824 8759 6452		
मेरा आधार, मेरी पहचान			1947   help@uidai.gov.in   www.uidai.gov.in		